

JOURNAL OF

# PATHOLOGY

OF NEPAL

ISSN: 2091-0908 (online)

pISSN : 2091-0797  
VOL 5 | Issue 10  
September 2015



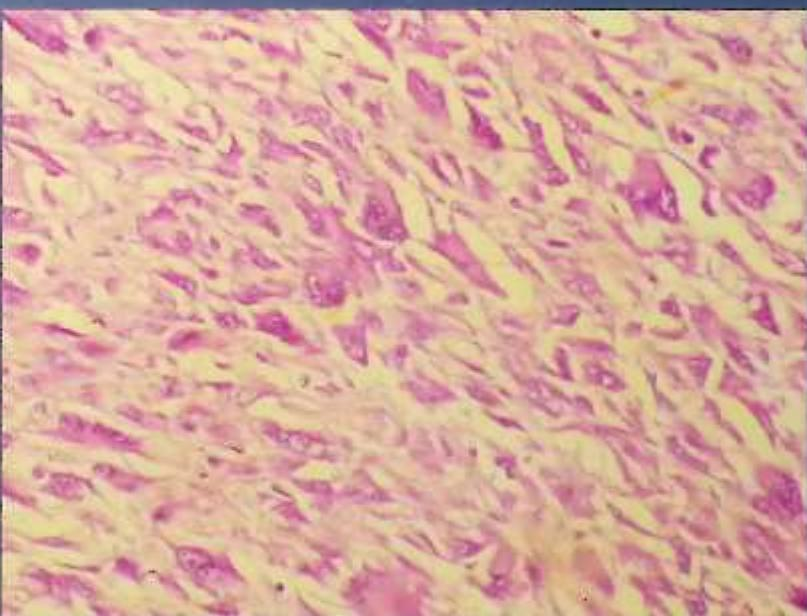

An Official  
Publication of





TABLE OF CONTENT

EDITORIAL

- 1 Quality system for Medical laboratories

Z-2-9323

2059199192

J  
676

J 2015

→ Pathology

ORIGINAL ARTICLES

- 791-797** Correlation between Robinson's cytological grading with Modified Bloom-Richardson histopathological grading for Breast carcinoma  
*Chalise S<sup>1</sup>, Jha A<sup>2</sup>, Neupane PR<sup>1</sup>, Pradhan SB<sup>1</sup>, Pathak R<sup>1</sup>*
- 798-805** Papillary carcinoma thyroid - A 11 year epidemiological study with histopathological correlation in a tertiary care centre in South Malabar Region in Kerala, India  
*Ponniah A<sup>1</sup>, Elias LM<sup>2</sup>, Vijayan P<sup>1</sup>, Mohammed BA<sup>1</sup>, Deeksha T<sup>1</sup>, Naikath AS<sup>1</sup>, Saleem S<sup>1</sup>, Umashankar P<sup>1</sup>, Ilamza HK<sup>1</sup>, Ramakrishnan P<sup>1</sup>*
- 806-809** Mast cells in relation Helicobacter pylori and chronic active gastritis  
*KC Geetika<sup>1</sup>, KC Shiva Raj<sup>1</sup>*
- 810-813** Histopathology of erosional biopsies  
*Baral R<sup>1</sup>, Sharma BP<sup>1</sup>, Sherpa P<sup>1</sup>*
- 814-816** Patterns of lymphadenopathy on fine needle aspiration cytology in eastern Nepal  
*Maitali N<sup>1</sup>, Siwal RD<sup>1</sup>*
- 817-819** Cytomorphological study of palpable breast lump  
*Choudhury PK<sup>1</sup>, Koirala A<sup>2</sup>, Rimil HS<sup>1</sup>, Deo A<sup>1</sup>*
- 820-823** Cervical pap smear- A prospective study in a tertiary hospital  
*Pudusaini S<sup>1</sup>, Prasad KBR<sup>1</sup>, Rauniyar SK<sup>1</sup>, Pathak R<sup>1</sup>, Pandit K<sup>1</sup>, Koirala S<sup>1</sup>, Kafle S<sup>1</sup>*
- 824-833** A cytomorphometric analysis of the oral mucosa in patients with type 2 diabetes mellitus  
*Lamichhane RS<sup>1</sup>, Boos K<sup>1</sup>, Natrajan S<sup>1</sup>, Shrestha M<sup>1</sup>*
- 834-840** Histological evaluation of 400 cholecystectomy specimens  
*Kumar H<sup>1</sup>, Kini H<sup>2</sup>, Tiwari A<sup>1</sup>*

(Continued on following page)

Cover Legend:

Sections from Soft tissue tumor processed by microwave method (HE stain, 40x).

- 841-846** Changing perspective on tissue processing - comparison of microwave histoprocessing method with the conventional method  
*Shreshta G<sup>1</sup>, Karki S<sup>1</sup>, Pradhan A<sup>1</sup>*
- 847-849** A retrospective analysis of cervical smears for detection of precancerous lesions  
*Jha A<sup>2</sup>, Chaturvedi AK<sup>2</sup>*
- 850-858** Distribution of hemoglobinopathies in patients presenting for electrophoresis and comparison of result with High performance liquid chromatography  
*Jha R<sup>1</sup>*

#### REVIEW ARTICLES

- 859-864** Errors : Detection and minimization in histopathology laboratories  
*Karki S<sup>1</sup>*
- 865-868** Organizational Culture and its Implications on Infection Prevention and Control  
*Baral R<sup>1</sup>*

#### CASE REPORT

- 869-871** Primary small cell carcinoma of urinary bladder  
*Kushwah A<sup>1</sup>, Koirala A<sup>2</sup>, Shreshta A<sup>1</sup>*
- 872-874** Primary malignant mucosal melanoma of the larynx: A case report and literature review  
*Khadka SS<sup>1</sup>, Min Chu Lee<sup>1</sup>, Karki AB<sup>2</sup>*
- 875-878** T-cell lymphoblastic lymphoma with generalized lymphadenopathy and bone marrow involvement  
*Pant AD<sup>1</sup>*
- 879-881** Primary intraosseous lymphoma at right femur  
*Upadhyaya P<sup>1</sup>, Karki S<sup>1</sup>, Pandyal P<sup>1</sup>, Shrestha G<sup>1</sup>, Shrestha A<sup>1</sup>, Basti-koti S<sup>1</sup>*
- 882-884** JOURNAL OF PATHOLOGY OF NEPAL (JPN) GUIDELINES TO AUTHORS