JOURNAL OF
PATHOLOGY
OF NEPAL

ISSN: 2091-0908 (Online)

pISSN : 2091-0797
VOL 7 | Issue 13
March 2017



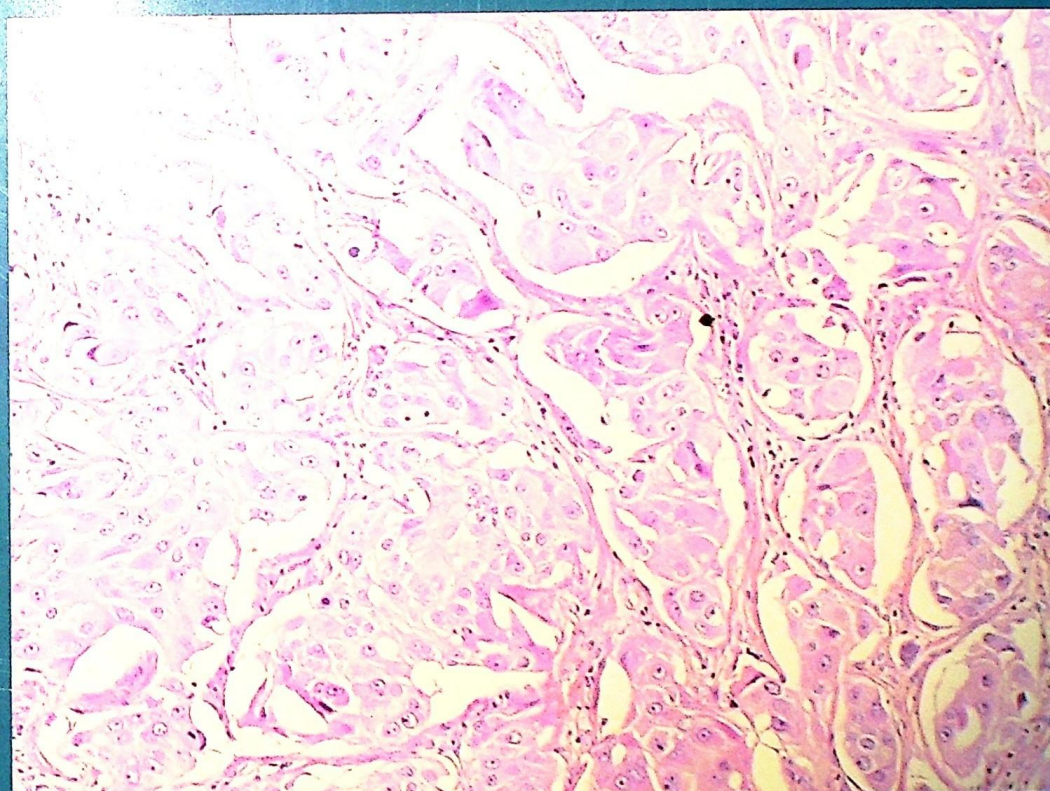

An Official
Publication of



द.वि. २९९३
२०८१/१२/१९

JOURNAL OF

PATHOLOGY

OF NEPAL



An official publication of
ACPN, IAP-ND

ISSN:2091-0797

March 2017

Vol. 7 | No. 1 | Issue 13

TABLE OF CONTENT

EDITORIAL

- I Ahh! Pathology

ORIGINAL ARTICLES

- 1054-1058** Fine needle aspiration cytology of thyroid and its correlation with serological findings
Karki S¹, Shrestha A¹
- 1059-1061** Bacteriological profile and their antimicrobial susceptibility pattern in central venous catheter tip culture
Sapkota J¹, Mishra B¹, Jha B¹, Sharma M¹
- 1062-1065** Spectrum of histomorphological diagnosis in cystoscopic bladder biopsies
Thapa R¹, Lakhey M¹, Bhatta AD²
- 1066-1069** Bacteriological profile and antibiotic sensitivity pattern in patients with urinary tract infection
Subedi N¹, Pudasaini S²
- 1070-1073** Correlation of visual inspection with cytological and histopathological findings in cervical neoplasia
Sherpa P¹, Pant AD²
- 1074-1077** Study of prostatic pathology and its correlation with prostate specific antigen
Hirachand S¹, Dangol UMS², Pradhanang S¹, Acharya S¹
- 1078-1083** Grading, staging and Nottingham prognostic index scoring of breast carcinoma
Pradhan A¹, Paudyal P¹, Sinha AK¹, Agrawal CS²
- 1084-1086** Histopathological analysis of hysterectomy specimens: one year study
Baral R¹, Sherpa P¹, Gautam D¹
- 1087-1090** Histopathological pattern of testicular lesion
Baidya R¹, Sigdel B¹, Baidya NL²

(Continued on following page)

Cover Legend:

Carcinoma with apocrine differentiation showing cells having enlarged nuclei, prominent nucleoli and abundant eosinophilic cytoplasm (HE stain, x100).

- 1091-1094** Blood lead level among school children in an industrial city of Nepal
Gautam K¹, Pradhan S², Thuppil V³, Pyakurel D¹, Shrestha A¹

- 1095-1102** Clinicohistopathological correlation of leprosy
Shrestha A¹, Chauhan S², Mathur M³

- 1103-1110** Role of sepsis screening in early diagnosis of neonatal sepsis
Lakhey A¹, Shakya H²

REVIEW ARTICLES

- 1111-1117** Rational clinical use of blood and blood products- A summary
Ghartimagar D¹

- 1118-1123** Celiac disease and its histopathology
Pudasaini S¹

CASE REPORT

- 1124-1126** Orbital lymphoma in an elderly patient
Ghartimagar D¹, Ghosh A¹, Shrestha MK², Karki S³, Shrestha S¹, Thapa S¹, Talwar OP¹

- 1127-1129** Primary nasal meningioma- A case report
Ghosh A¹, Ghartimagar G¹, Thapa S¹, Shrestha MK², Talwar OP¹

- 1130-1132** Hydrops fetalis secondary to supradiaphragmatic extrapulmonary sequestration with congenital cystic adenomatoid malformation
Shukla S¹, Kini H², Ilias ML³, Gautam K⁴

- 1133-1135** Pleomorphic adenoma of nasal septum: A case report
Paudyal P¹, Pande K¹, Pradhan A¹, Shah R¹, Upadhyaya P¹, Thapa S²

LETTER TO THE EDITOR

- 1136-1137** Spectrum of giant cells and its significance on FNAC in breast lesions
Dayal S¹, Mathur M², Gupta V³

- 1138-1140** JOURNAL OF PATHOLOGY OF NEPAL (JPN) GUIDELINES TO AUTHORS
-