

JOURNAL OF

ISSN: 2091-0908 (Online)

PATHOLOGY

OF NEPAL

ISSN : 2091-0797
VOL 5 | Issue 10
September 2015



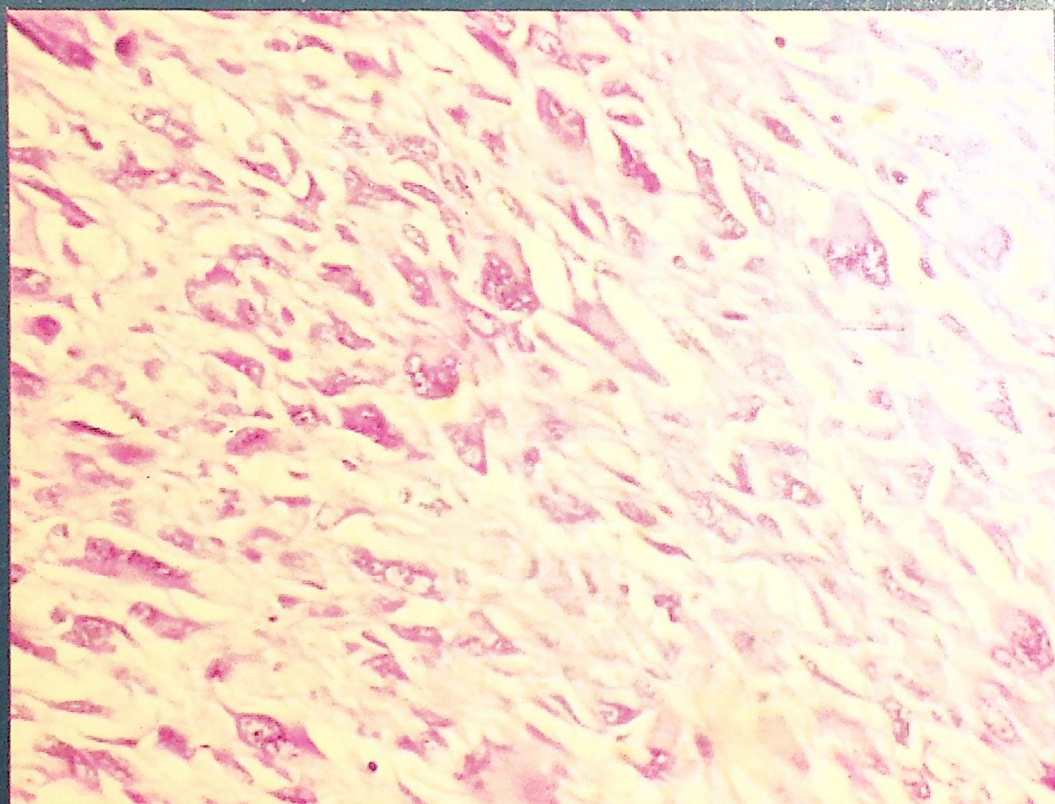

An Official
Publication of



JOURNAL OF PATHOLOGY OF NEPAL



An official publication of
ACPN, IAP-ND

ISSN:2091-0797

September 2015

Vol. 5 | No. 2 | Issue 10

TABLE OF CONTENT

EDITORIAL

- I Quality system for Medical laboratories

ORIGINAL ARTICLES

- 791-797** Correlation between Robinson's cytological grading with Modified Bloom-Richardson histopathological grading for Breast carcinoma
Chalise S¹, Jha A², Neupane PR³, Pradhan SB⁴, Pathak R⁵
- 798-805** Papillary carcinoma thyroid - A 11 year epidemiological study with histopathological correlation in a tertiary care centre in South Malabar Region in Kerala, India
Ponniiah A¹, Ilias LM¹, Vijayan P¹, Mohammed BA¹, Deeshma T², Nalakath AS¹, Saleem S¹, Umasankar P¹, Hamza HK¹, Ramakrishnan J¹
- 806-809** Mast cells in relation Helicobacter pylori and chronic active gastritis
KC Geetika¹, KC Shiva Raj¹
- 810-813** Histopathology of orodental biopsies
Baral R¹, Sharma BP², Sherpa P¹
- 814-816** Patterns of lymphadenopathy on fine needle aspiration cytology in eastern Nepal
Mainali N¹, Suwal RB²
- 817-819** Cytomorphological study of palpable breast lump
Choudhary PK¹, Koirala A², Rimal HS³, Deo A³
- 820-823** Cervical pap smear- A prospective study in a tertiary hospital
Pudasaini S¹, Prasad KBR¹, Rauniyar SK¹, Pathak R¹, Pande K¹, Koirala S¹, Kafle S¹
- 824-833** A cytomorphometric analysis of the oral mucosa in patients with type 2 diabetes mellitus
Lamichhane RS¹, Boaz K², Natrajan S², Shrestha M³
- 834-840** Histological evaluation of 400 cholecystectomy specimens
Kumar H¹, Kini H², Tiwari A³

(Continued on following page)

Cover Legend:

Sections from Soft tissue tumor processed by microwave method (HE stain, 40x).

(Contents Continued)

- 841-846** Changing perspective on tissue processing - comparison of microwave histoprocessing method with the conventional method
Shrestha G¹, Karki S¹, Pradhan A¹
- 847-849** A retrospective analysis of cervical smears for detection of precancerous lesions
Jha A¹, Chaurasia AK²
- 850-858** Distribution of hemoglobinopathies in patients presenting for electrophoresis and comparison of result with High performance liquid chromatography
Jha R¹

REVIEW ARTICLES

- 859-864** Errors : Detection and minimization in histopathology laboratories
Karki S¹
- 865-868** Organizational Culture and its Implications on Infection Prevention and Control
Baral R¹

CASE REPORT

- 869-871** Primary small cell carcinoma of urinary bladder
Kushwah A¹, Koirala A², Shrestha A¹
- 872-874** Primary malignant mucosal melanoma of the larynx: A case report and literature review
Khadka SS¹, Min Chu Lee¹, Karki AB²
- 875-878** T-cell lymphoblastic lymphoma with generalized lymphadenopathy and bone marrow involvement
Pant AD¹
- 879-881** Primary intraosseous lymphoma at right femur
Upadhyaya P¹, Karki S¹, Paudyal P¹, Shrestha G¹, Shrestha A¹, Basta-koti S¹
- 882-884** JOURNAL OF PATHOLOGY OF NEPAL (JPN) GUIDELINES TO AUTHORS
-