JOURNAL OF
PATHOLOGY
OF NEPAL

ISSN: 2091-0908 (online)

pISSN : 2091-0797
VOL 6 | Issue 12
September 2016



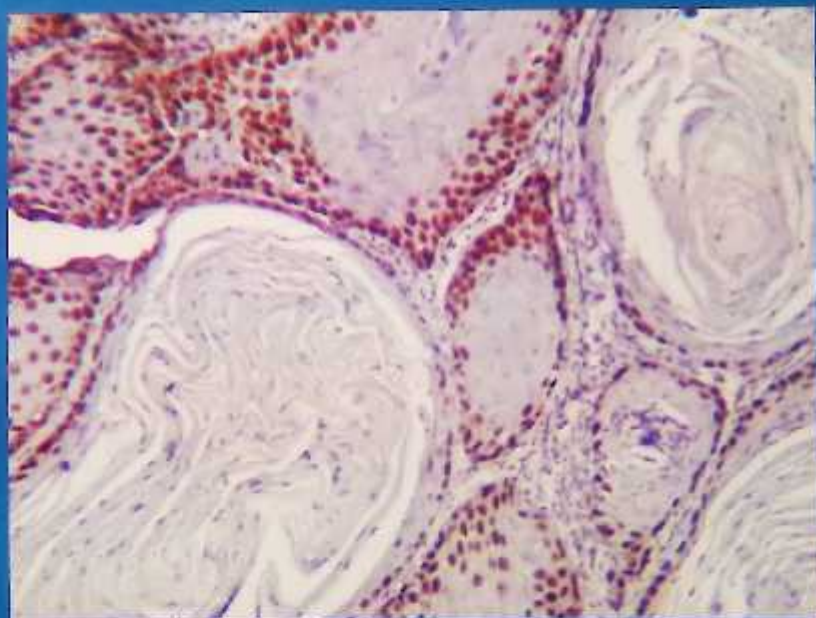

An Official
Publication of



TABLE OF CONTENT

EDITORIAL

- 1 Hand Hygiene: Do we follow it seriously? *Dr. J. - 9330*
2079199194

ORIGINAL ARTICLES

- 975-980 Histopathological spectrum of Psoriasiform dermatitis
Jayalukshmy P¹, Babitha AM², Sankar S³, Nandakumar G⁴
- 981-984 Malignant transformation arising in mature cystic teratoma
Sherpa P¹, Baral R¹, Kansakar TK¹
- 985-989 Fine needle aspiration cytology of head and neck lesions and its correlation with histopathology
Pothak R¹, Prasad KBR¹, Ranniyar SK¹, Pudasaini S¹, Pande K¹, Koirala S¹, Kafle S¹, Jha A¹, Chalise S¹, Basynat A²
- 990-993 Comparison of semen analysis by manual and automated method
Chattarasia AK¹, Sinha AK², Upadhyay P²
- 994-997 Etiological study of microcytic hypochromic anemia
Kafle S¹, Lakhey M¹
- 998-1000 Clinico- bacterial correlation of bacterial index in hansen's disease
Jha SM¹, Dangol AKS², Shokya S¹, Jha B¹
- 1001-1004 Profiles of histopathological lesions of urinary bladder: A five years study
Shrestha Piya E¹, Karmacharya K¹
- 1005-1007 Papillary carcinoma thyroid – A cytomorphological study
Bhat A¹, Varma L¹, Fernandes H¹, Jayaprakash CS¹
- 1008-1012 Role of pleural fluid adenosine deaminase activity and lymphocytosis in the etiological diagnosis
Pande K¹, Shrestha S², Shrestha A², Prasad KBR¹, SK Ranniyar¹, Pudasaini S¹, Pothak R¹

(Continued on following page)

Cover Legend:

Squamous cell carcinoma showing p53 expression and negative staining in keratinized areas (p53 IHC, X100).

- 1013-1017** p53 immunohistochemical staining patterns in oral squamous cell carcinoma
Dundy G¹, Kumar IP, Singh A¹, Chandrakanta¹
- 1018-1020** Thyroid disorders in women with dysfunctional uterine bleeding
Subedi S¹, Banerjee B¹, C.Mantisha¹
- 1021-1027** Morphological changes in the Heart in unrelated deaths
Ilias LM¹, Anupama P¹, Gautam K², Shukla S³, Pai MR⁴, Babitha AM⁵, Vijayan P¹, Sideeqe N A¹, Suleem S¹, Umasankar P²

REVIEW ARTICLES

- 1028-1033** Prostatic intraepithelial neoplasia- the story evolves
Pradhan SV¹, Sharan P¹
- 1034-1039** Glucose-6-phosphate dehydrogenase- History and diagnosis
Gautam K¹

CASE REPORT

- 1040-1042** Intraosseous lipoma- A rare cause of 'cystic' lesion of calcaneum
Vijayan P¹, Babitha AM¹, Ilias LM¹, Ponniah A¹
- 1043-1045** Odontogenic myxofibroma- Report of a rare entity
Paudel P¹, Bajracharya D¹, Bhattacharyya S¹, Bajracharya D¹, Singh S², Pokhrel P², Desai B²
- 1046-1047** Amoebic chronic appendicitis: a rare entity
Krishna M¹
- 1048-1050** Tonsillar tuberculosis : Case report
Karki S¹, Karki D¹

- 1051-1053** JOURNAL OF PATHOLOGY OF NEPAL (JPN) GUIDELINES TO AUTHORS
-