JOURNAL OF
PATHOLOGY
OF NEPAL

ISSN: 2091-0908 (Online)

pISSN : 2091-0797
VOL 5 | Issue 9
March 2015



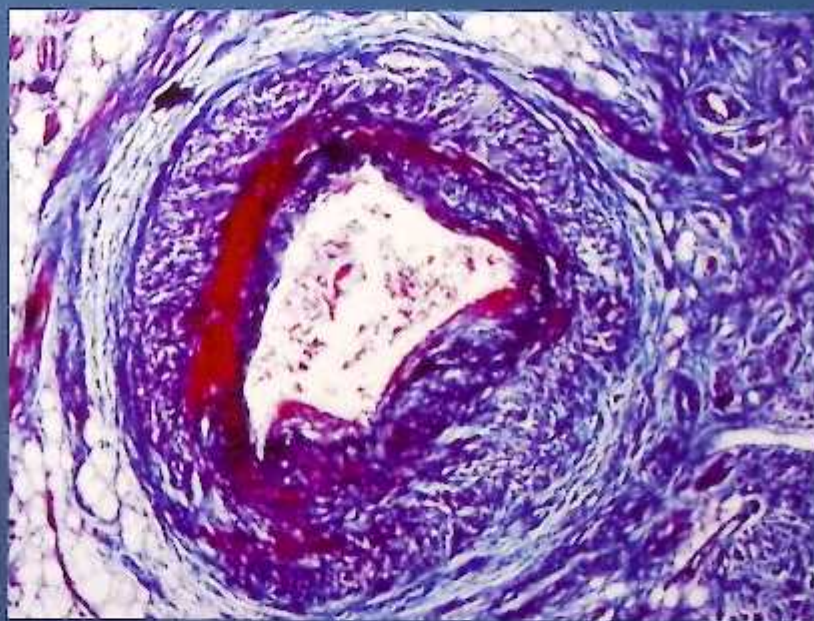

An Official
Publication of



TABLE OF CONTENT

EDITORIAL

- I Quality system for Medical laboratories

ORIGINAL ARTICLES

- 691-695 Evaluation of bone marrow in cases of pancytopenia in a tertiary care hospital
Vaidya S¹
- 696-704 The expression of Cx43, TGF β /Smads signaling pathways and PCNA in the occurrence and development of gastric carcinoma and the relationship among them
Chen-Hui Li¹, Hai-Wang Lin¹, Li-Hui Pan², Sahi R¹, Xing Zhao¹, Yu Cheng¹
- 705-708 Epidemiological and serological profiles of TORCH infection in pregnancy
Pradhan SP
- 709-716 Cardiac conduction system: A detailed study in 46 cases of sudden death
Ilias LM¹, Pai MR², Shukla S³, Pomiah A⁴, Gautam K⁵, Vijayan P⁶
- 717-719 Histopathological study of cystoscopic bladder biopsies
Baidya R¹, Sigdel B¹, Baidya NL²
- 720-723 Incidental Enterobius Vermicularis infestation in surgically removed appendices with a clinical diagnosis of acute appendicitis: A retrospective analysis
Upadhyaya P¹, Sinha AK¹, Agarwal M², Pandya P¹, Shrestha A¹
- 724-727 Retinoblastoma: An institutional experience
Karki S¹, Upadhyaya P¹, Agarwal M², Maharjan KK¹, Lavaju P²
- 728-733 Spectrum of skin adnexal tumors with eccrine and apocrine differentiation - A single institution study of 40 cases with clinicopathological correlation histopathology
Vijayan P¹, Nayak R²
- 734-739 Assessment of Candidal carriage in patients with Type II Diabetes Mellitus
Lamichhane RS¹, Boaz K², Natarajan S³, Shrestha M⁴

(Continued on following page)

Cover Legend:

Fibromuscular dysplasia of SA node artery (MT Stain, X 40).

- 740-747** *Bone marrow touch imprint smears as an adjunct to bone marrow aspiration smears in hematological disorders*
Upadhyaya Baskota S¹, Joshi A R², Singh S.K¹
- 748-752** *p53 Expression in Oral cancer: A study of 50 cases*
Ghanghoria S¹, Ghanghoria Arvind², Shukla Aksharaditya¹
- 753-756** *Expressions of HPV 16 E6 in esophageal carcinoma and its clinical significance*
Xing Zhao¹, Sahi R², Yu-Yang Zhao¹, Jin Wang¹, Chun- Hui Li²

REVIEW ARTICLES

- 757-766** *Pathology of inflammatory bowel disease*
KC Shiva Raj¹
- 767-774** *Anti-Nuclear antibodies: Current concepts and future direction for diagnosing connective tissue disease.*
Gautam K¹

CASE REPORT

- 775-778** *Low grade endometrial stromal sarcoma - A series of 4 cases and review of relevant literature*
Vijayan P¹, Ilias LM¹, Panniah A¹, Mohammed BA¹
- 779-781** *FNAC induced histological changes in warthin tumor mimicking as cancer*
Sirha NK¹
- 782-784** *Coexistent squamous cell carcinoma and tuberculosis in cervix - A rare occurrence*
Raije P¹, Bhandari S²
- 785-787** *Prostatic cancer with metastasis to the testis - A case report*
Chapagain U¹, Neupane S¹, Tildhar S¹, Pradhananga S¹, Basnet RB¹, Regmi S²

- 788-790** **JOURNAL OF PATHOLOGY OF NEPAL (JPN) GUIDELINES TO AUTHORS**
-