JOURNAL OF
PATHOLOGY
OF NEPAL

ISSN: 2091-0908 (Online)

pISSN : 2091-0797
VOL 4 | Issue 7
March 2014



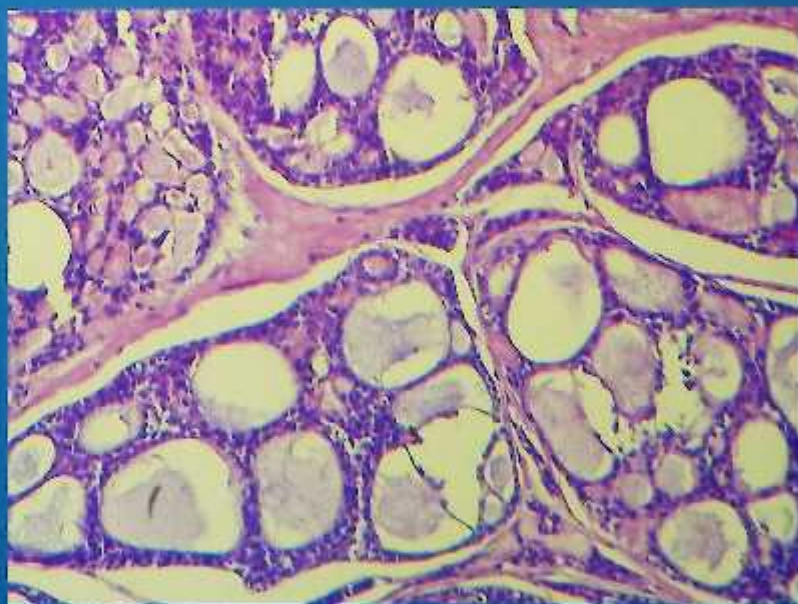

An Official
Publication of





TABLE OF CONTENT

2.5-9326

2079199194

EDITORIAL

- I** Handling the "difficult" biopsy specimen

ORIGINAL ARTICLES

- 520-524** Histopathological Pattern of Salivary Gland Tumors
Shrestha S¹, Pandey G¹, Puri C.B¹, Bhattarai R¹, Shahi R¹
- 525-529** Influence of Donor demographics on the platelet Yield during Plateletpheresis
Mangwana S¹
- 530-533** Clinicopathological features of pilomatricoma cases: Analysis of 21 cases
Ghartimagar D¹, Ghosh A¹, Gautam K², Thapa S¹, Shrestha SR¹, Narasimhan R¹
- 534-538** Correlation of bone marrow aspiration and biopsy findings in diagnosing hematological disorders – a study of 89 cases
Parajuli S¹, Tuladhar A¹
- 539-543** Spectrum of ovarian tumors in a referral hospital in Nepal
Valiyya S¹, Sharma P², KC S³, Valiyya SA⁴
- 544-547** Smear technique for intraoperative diagnosis of central nervous system neoplasms
Shrestha S¹, Thapa BK², Bhattarai B²
- 548-551** Antibiotic susceptibility pattern of staphylococcus aureus and methicillin-resistant staphylococcus aureus in a tertiary care hospital
Bhatti CL¹, Karki BMS², Bural B¹, Gautam S², Shah A¹, Chaudhary A¹
- 552-559** Utility of prospective step sections in diagnostic skin histopathology for small biopsies.
Kattel G¹, Sinha A K², Agrawal S²
- 560-564** Significance of analysing chemical composition of renal stones
Koirala S¹

(Continued on following page)

Cover Legend:

Microscopic picture of Typical adenoid cystic carcinoma showing cribriform pattern (HE stain, X 200).

- 565-569** Transbronchial needle aspiration cytology of endobronchial abnormalities: does it increase the positivity rates of bronchoscopy
Thapa B¹, Sapkota R¹, Shrestha KR¹, Sayami P¹, Sayami G²
- 570-575** A study on Microvascular Density in Breast Carcinoma
Pyakurel D¹, Karki S², Agrawal CS³
- 576-579** Automated urinalysis: First experiences and comparison of automated urinalysis system and manual microscopy
Gautam K¹, Pyakurel D¹

REVIEW ARTICLES

- 580-583** The Molecular Pathology of Thyroid Neoplasms
Thapa JB¹
- 584-590** Thyroid function tests and its interpretation
KC Shiva Raj¹

CASE REPORT

- 591-593** Lymph node infarction and Lymphoma
Pai R¹, Ghartimagar D¹, Khadilkar U¹, Pai M¹, Kini A¹
- 594-596** Metaplastic Carcinoma of Breast
Dewosi N¹, Bhattacharya D², Sarkar PG², Das M², Ghosh S², Ghosh TK²
- 597-599** Invasive lobular carcinoma co-existing with benign phylloides tumor
Shrestha S¹, Sigdel B¹, Pande K¹, Gurung B¹
- 600-602** Primary pure squamous cell carcinoma of breast in a young female - a rare occurrence
Raja P¹, Bhandari S¹, Gujrati R²
- 603** *ACP^N Events*

- 604-606** JOURNAL OF PATHOLOGY OF NEPAL (JPN) GUIDELINES TO AUTHORS