

JOURNAL OF PATHOLOGY OF NEPAL

ISSN: 2091-0797
VOL 3 | Issue 6
September 2013

An Official
Publication of

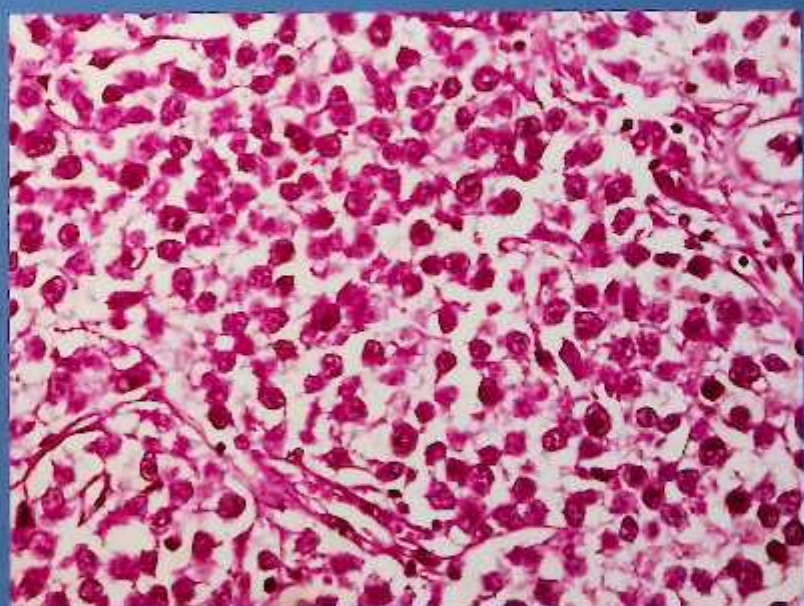

TABLE OF CONTENT

EDITORIAL

- I Right test cycle

ORIGINAL ARTICLES

- 433-436 Accuracy of fine needle aspiration cytology in diagnosis of thyroid swelling.
Hirachand S¹, Moharjan M², Lakhey M³, Thapa R⁴, Kaffle S⁵
- 437-440 Analysis of sickle hemoglobin
Shrestha A¹, Kurki S²
- 441-446 Ovarian Germ Cell Tumor – Histopathological and statistical analysis
Ghosh A¹, Gharti Magar D², Sahian B³, Narasimhan R⁴, Talwar OP⁵
- 447-451 Value of Bone marrow Examination in Pyrexia of unknown origin
Jha A¹, Sarala R²
- 452-458 Clinico-histopathological correlation of skin biopsies in leprosy
Manandhar U¹, Adhikari RC², Sayami G³
- 459-463 Donor Hemovigilance Programme in managing Blood Transfusion Needs: Complications of Whole Blood Donation
Mangvana S¹
- 464-468 Granulomatous inflammation: A histopathological study
Adhikari RC¹, Shrestha KB², Sayami G³
- 469-471 Study of microbial flora in indwelling Catheter, Drains, CVP lines and Endotracheal tubes in a Teaching Hospital
Pradhan SB¹, Dhakawa R², Shrestha CD³
- 472-475 Myriad of histopathological features of malignancy in Xeroderma pigmentosum
Kurki S¹, Pandey G², Bhattarai N³

(Continued on following page)

Cover Legend:

Microscopic picture of dysgerminoma showing tumor cells in diffuse sheets separated by thin fibrous septae lymphocytes and capillaries (HE stain, X400)

- 476-481 Study of megakaryocytes in bone marrow aspiration smears in patients with thrombocytopenia
Choudhary PK¹, Sing SK¹, Basnet RB¹
- 482-486 Comparison of the Diagnostic Accuracy of Cell Block with cytology smear in serous effusions
Bista P¹
- 487-490 Lymphoid associated antigen expression in new cases of Acute Myeloid Leukemia
Jha R¹, Grover G², Basu P³

REVIEW ARTICLES

- 491-496 Redefining Cirrhosis – a brief review
Pradhan SP¹
- 497-501 Exploring the acute myeloid leukaemias
Thapa JB¹

CASE REPORT

- 502-504 Aspergillus endocarditis presenting as acute right lower limb pain
Ghosh P¹, Shah K²
- 505-508 Pregnancy with papillary serous cyst neoplasm- series of three cases
Bhutaria BP¹, Chattopadhyay S¹, Baverjee LP¹, Jana N²
- 509-511 Retroperitoneal Paraneoplastic Castleman's Disease: A case report
Shrestha S¹, Nepal U², Lamichhane N², Chhetri P¹
- 512-514 Pathological Diagnosis of Peritoneal Loose body: a case report
Rajbhandari M¹, Karmacharya A², Shrestha S¹

- 515-519 JOURNAL OF PATHOLOGY OF NEPAL (JPN) GUIDELINES TO AUTHORS
-